

International Journal of Radiology and Diagnostic Imaging



E-ISSN: 2664-4444
P-ISSN: 2664-4436
www.radiologypaper.com
IJRDI 2023; 6(1): 36-38
Received: 08-10-2022
Accepted: 12-11-2022

Dr. Riya Jindal
Junior Resident, Department
of Radiodiagnosis, ERA's
Lucknow Medical College and
Hospital, Lucknow, Uttar
Pradesh, India

Dr. Sachin Khanduri
Professor and HOD,
Department of Radiodiagnosis,
ERA's Lucknow Medical
College and Hospital,
Lucknow, Uttar Pradesh,
India

Dr. Rahul Kumar
Junior Resident, Department
of Radiodiagnosis, ERA's
Lucknow Medical College and
Hospital, Lucknow, Uttar
Pradesh, India

Corresponding Author:
Dr. Riya Jindal
Junior Resident, Department
of Radiodiagnosis, ERA's
Lucknow Medical College and
Hospital, Lucknow, Uttar
Pradesh, India

VACTERL association with non-rotated bowel: A rare case report

Dr. Riya Jindal, Dr. Sachin Khanduri and Dr. Rahul Kumar

DOI: <http://dx.doi.org/10.33545/26644436.2023.v6.i1a.303>

Abstract

VACTERL is an acronym for a group of congenital anomalies where V stands for vertebral defects or vascular anomalies (single umbilical artery), A stands for anal atresia, C stands for cardiac defects, TE denotes trachea-esophageal fistula, R stands for renal abnormalities and L stands for limb defects such as polydactyly or syndactyly. At least, three of above features are considered necessary for diagnosis of the condition [1].

It may or may not be associated with other bowel pathologies (most commonly duodenal obstruction).

If there is accompanying hydrocephalus, then the term VACTERL-H is used.

The estimated incidence is 1 in 10,000 – 40,000 births. Few familial cases have been identified and maternal diabetes and maternal diabetes is only environmental influence implicated. It is called an association, rather than a syndrome because the complications are not pathogenetically related, tend to occur more frequently than expected and are thought to be linked to embryonic mesodermal defects.

It is thought to be autosomal recessive in nature [2].

It has been statistically associated with maternal exposure to exogenous sex hormones during the first trimester of pregnancy [3].

It has also been associated with Fanconi Anemia [4].

Keywords: VACTERL, vertebra, anal, trachea-esophageal, limb defects

Introduction

Case

Here we present a case report of a 10yr old female child, a known post operative case of anal atresia, presented to OPD with chief complaints of pain around umbilicus and pain in left flank. No limb defects were noted on inspection.

A Contrast enhanced Computed Tomography (CECT) was conducted in our Radiology department.

The CECT was scanned in phases as follows

1. Non- Contrast Whole Abdomen
2. Arterial phase
3. Cortico- Medullary phase
4. Nephrogram
5. Urography phase

Following findings were noted

1. Non – rotated left kidney with duplex collecting system and bifid ureter. One of the double moiety ureters drained just medially and inferiorly to another ureter into bladder. No ectopic ureter insertion was noted. Normal enhancement and excretion of dye was noted in both kidneys.
2. Bifid spinous process of S1 vertebra with a sclerotic focus
3. Most of the jejunal and ileal loops were located on right side of abdomen with caecum and appendix located higher up just on left side of midline. Appendix was noted inferior to stomach. Ascending colon was also noted on left side of midline suggestive of Non-rotation of Bowel.
4. Spleen was also noted to be slightly lowered down in position.



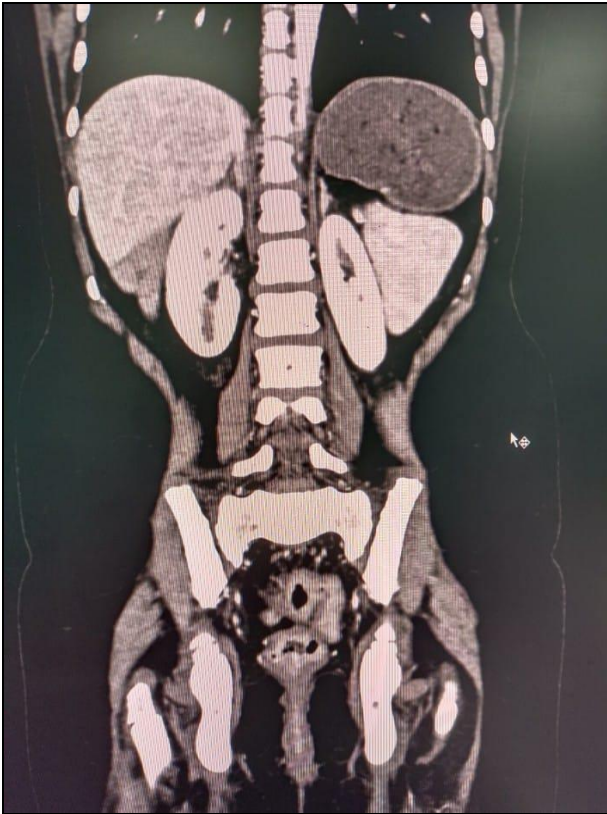

Fig 1: Represent Non – rotated left kidney with duplex collecting system and bifid ureter. One of the double moiety ureter drained just medially and inferiorly to other ureter into bladder. No ectopic ureter insertion was noted. Normal enhancement and excretion of dye was noted in both kidneys with mildly lowered down position of spleen.



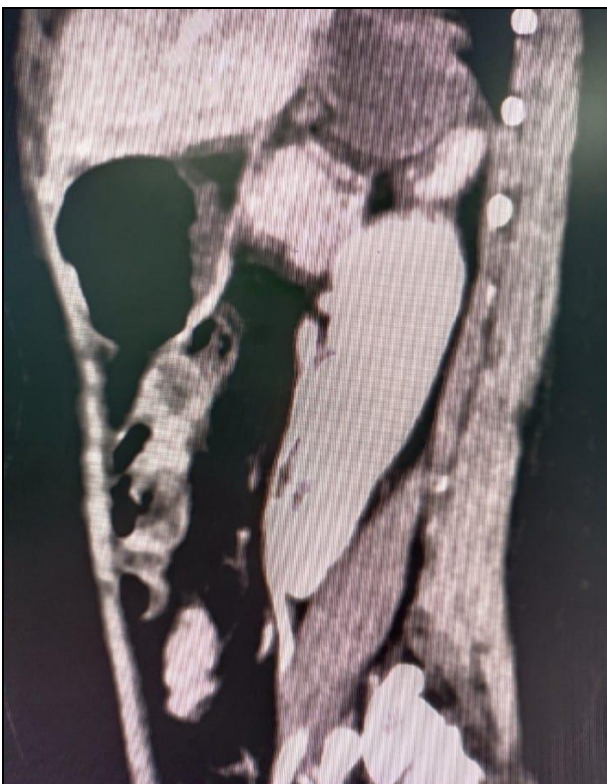

Fig 2: Non – rotated left kidney with duplex collecting system and bifid ureter. One of the double moiety ureter drained just medially and inferiorly to other ureter into bladder. No ectopic ureter insertion was noted. Normal enhancement and excretion of dye was noted in both kidneys.

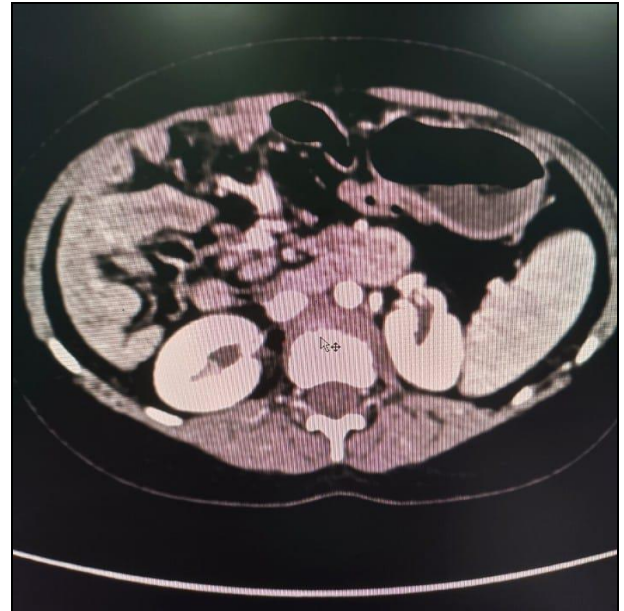

Fig 3: represents- Most of the jejunal and ileal loops were located on right side of abdomen with caecum and appendix located higher up just on left side of midline. Appendix was noted inferior to stomach. Ascending colon was also noted on left side of midline suggestive of Non- rotation of Bowel.

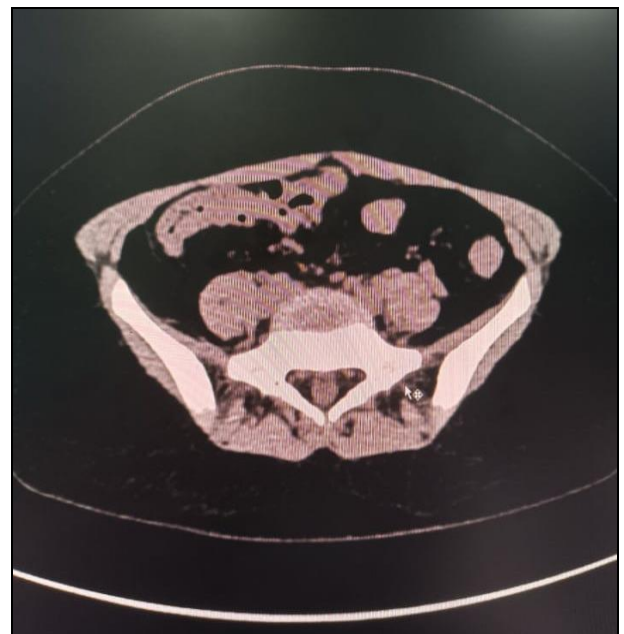

Fig 4: represents- bifid sacral spine.

Discussion

Patients with a combination of multi-system congenital anomalies affecting the vertebral column (V), anus and/or rec-tum (A), heart (C), trachea and/or esophagus (TE), kidneys (R), and limbs (L) may be diagnosed as having a VACTERL syn-drome; 3 of which are required for the diagnosis.

The Hedgehog gene (Hh) has been identified as a crucial ligand involved in the signaling pathways of organogenesis, including the development of the gastrointestinal tract [8].

Ab-normalities in the Hh signaling pathway have been implicated in the myriad of disorders associated with VACTERL syndrome and congenital duodenal obstruction. At birth, our patient presented with anal atresia which was documented and surgically corrected [5].

Ten years later, our patient presented with pain around umbilicus and in left flank.

On CECT, we detected bifid sacral spine with malrotated left kidney with duplex collecting system and bifid ureter. Thereby, along with anal atresia, three criteria required for VACTERL association have been fulfilled. Also, it was also associated with non – rotated bowel and mildly lowered spleen.

The other highlight of this case is although reports say that VACTERL babies with ipsilateral renal disorder have the same side limb defects, our case has a renal anomaly with no limb anomaly.

Conclusion

Various combinations of congenital anomalies must be in kept in mind, which may be used to assist the pediatricians in the diagnosis of such rare cases. These are rare congenital anomalies, which need team management. Thereby, a high degree of suspicion and knowledge of various combinations of congenital anomalies must be kept in mind by radiologists for betterment of these children. As children are the future of nation. Parental counseling also forms an integral part of this management.

Conflict of Interest

Not available

Financial Support

Not available

References

1. Padma S, Sundaram PS, Sonik B. A case of VACTERL and non-VACTERL association without the "V and L". *Indian J Nucl Med.* 2014 Jan;29(1):46-9. DOI:10.4103/0972-3919.125776. PMID: 24591785; PMCID: PMC3928753.
2. Gaillard F, Yap J, Yadegarfar M, *et al.* VACTERL association. Reference article, *Radiopaedia.org* (Accessed on 05 Jan 2023) <https://doi.org/10.53347/rID-2249>
3. Edward Lammer J, Dr. Jose Cordero F, Muin J. Khoury Exogenous sex hormone exposure and the risk for VACTERL association. First published; 1986 Oct
4. Alter B, Rosenberg PS. VACTERL-H Association and Fanconi Anemia. *Mol Syndromol.* 2013;4(1-2):87-93. DOI: 10.1159/000346035
5. Ylsupyoond^aiulian B. dragusindo^a Margaret E. Gallagher^{md}^b Paulclark^{do}^a VACTERL syndrome with late presentation of annular pancreas with duodenal web: Case report Received 15 February 2022, Accepted 22 February 2022, Available online 5 April 2022, Version of Record 5 April 2022.

How to Cite This Article

Jindal R, Khanduri S, Kumar R. Vacterl association with non-rotated bowel: A rare case report. *International Journal of Radiology and Diagnostic Imaging.* 2023;6(1):36-38.

Creative Commons (CC) License

This is an open access journal, and articles are distributed under the terms of the Creative Commons Attribution-NonCommercial-ShareAlike 4.0 International (CC BY-NC-SA 4.0) License, which allows others to remix, tweak, and build upon the work non-commercially, as long as appropriate credit is given and the new creations are licensed under the identical terms.