

International Journal of Radiology and Diagnostic Imaging



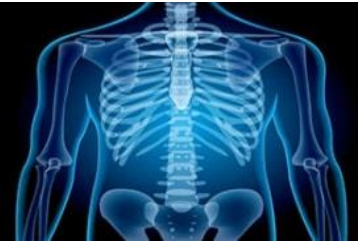

E-ISSN: 2664-4444
P-ISSN: 2664-4436
www.radiologypaper.com
IJRDI 2022; 5(4): 101-103
Received: 18-08-2022
Accepted: 22-09-2022

Dr. Sudhir Sachar
Mahatma Gandhi Medical
College and Research Institute,
Sri Balaji Vidyapeeth
University, Puducherry,
Puducherry Union Territory,
India

Dr. Arnel Arputha Sivarajan
Associate Professor,
Department of Radiodiagnosis,
Mahatma Gandhi Medical
College and Research Institute,
Sri Balaji Vidyapeeth
University, Puducherry,
Puducherry Union Territory,
India

Dr. Vasanth CJ
Department of Radiodiagnosis,
Mahatma Gandhi Medical
College and Research Institute,
Sri Balaji Vidyapeeth
University, Puducherry,
Puducherry Union Territory,
India

Dr. Saurabh Sachar
Assistant Professor,
Department of Radiodiagnosis
Shri Guru Ram Rai Institute
of Medical and Health Sciences
and Shri Mahant Indires, H,
Hospital, Patel Nagar,
Dehradun, Uttarakhand, India

Corresponding Author:

Dr. Sudhir Sachar
Mahatma Gandhi Medical
College and Research Institute,
Sri Balaji Vidyapeeth
University, Puducherry,
Puducherry Union Territory,
India

A rare case of Hirayama disease

Dr. Sudhir Sachar, Dr. Arnel Arputha Sivarajan, Dr. Vasanth CJ and Dr. Saurabh Sachar

DOI: <http://dx.doi.org/10.33545/26644436.2022.v5.i4b.293>

Abstract

Introduction: Hirayama disease is a form of cervical myelopathy common in male adolescents that affects distal upper extremities & anterior horn cells of spinal cord. It is a symmetrical lower motor weakness that is self-contained in hands & forearms.

Materials and Methods: Observational type of case study using MRI. 16 years male presented with inability to move his right index finger & decreased sensations for 3 months

Results: T2 sagittal images showed mild atrophy with flattening of cervical cord & displacement of posterior dura with compression on cord on dynamic flexion. Cord diameter was reduced suggestive of compression.

Conclusion: Based on the patient's clinical, electrophysiological, & radiological characteristics, "Hirayama disease" was diagnosed. In addition to physiotherapy, a cervical collar was used to treat him in order to avoid neck flexion & thus surgery was avoided.

Keywords: Hirayama disease, MRI, cervical myelopathy, compression of cervical cord by dural sac, necrosis of anterior horns of lower cervical cord, chronic microcirculatory alterations in area of anterior spinal artery by prolonged flexion

Introduction

Hirayama disease is a form of cervical myelopathy common in male adolescents that affects distal upper extremities & anterior horn cells of spinal cord. It is a symmetrical lower motor weakness that is self-contained in hands & forearms [1]. Asymmetric compression of cervical cord by dural sac is considered cause of this disorder [2]. Hallmark pathology being necrosis of anterior horns of lower cervical cord, is caused by chronic microcirculatory alterations in area of anterior spinal artery brought on by repeated or prolonged flexion[3]. Aim of this case report is to describe role of magnetic resonance imaging (MRI) as an effective diagnostic imaging tool in evaluation of Hirayama disease for early & effective management.

Materials and Methods

Observational type of case study using MRI. 16 years male presented with inability to move his right index finger & decreased sensations for 3 months. There was no history of trauma, prior hospitalization or any other comorbidities. A clinical diagnosis of Hirayama disease was suspected & patient advised MRI examination of cervical spine.

Results

T2 sagittal images showed mild atrophy with flattening of cervical cord at C4-C5 levels (figure 1). T2 sagittal dynamic flexion study showed ventral displacement of posterior dura with compression on cord & attenuated ventral adjacent subarachnoid spaces from C4 lower end to lower end of C6 (figure 2). Cord diameter on sagittal section at level of C5 was 0.72 cm on neutral position (figure 3) & 0.5 cm on flexion (figure 4) there by suggestive of reduced diameter due to compression. Crescentic area seen on flexion at the same site posteriorly.



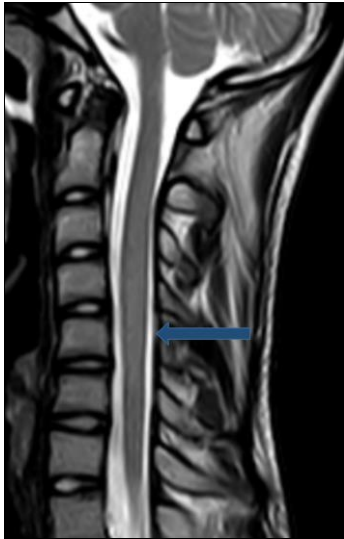

Fig 1: T2 sagittal images showed mild atrophy with flattening of cervical cord at C4-C5 levels



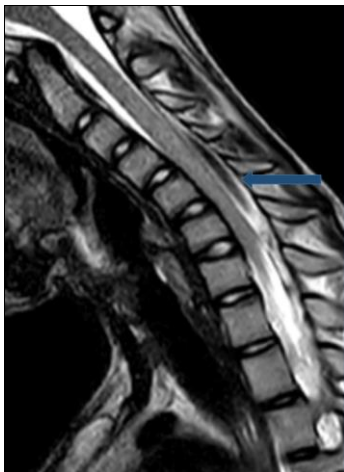

Fig 2: T2 sagittal dynamic flexion study showed ventral displacement of posterior dura with compression on cord & attenuated ventral adjacent subarachnoid spaces from C4 lower end to lower end of C6



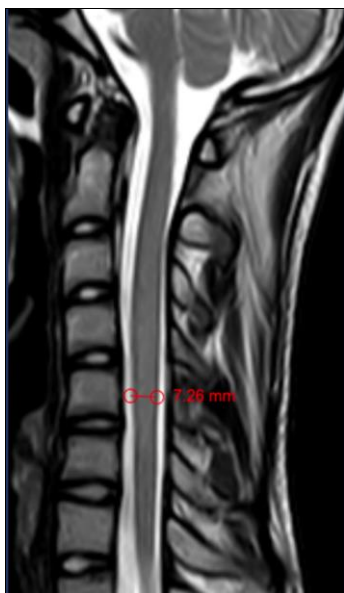

Fig 3: Cord diameter on sagittal section at level of C5 was 0.72 cm on neutral position



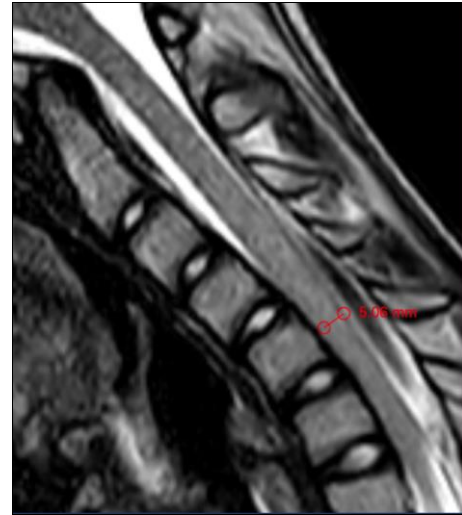

Fig 4: Cord diameter was 0.5 cm on flexion there by suggestive of reduced diameter due to compression. Crescentic area seen on flexion at the same site posteriorly.

Discussion

It is evident that MRI with flexion study can effectively depict compression with displacement of cervical cord responsible for this pathology. An early diagnosis allows cervical collars to be used to manage this condition & reduce need for lengthy surgical procedures ^[4].

Conclusion

Based on the patient's clinical, electrophysiological, & radiological characteristics, "Hirayama disease" was diagnosed. In addition to physiotherapy, a cervical collar was used to treat him in order to avoid neck flexion & thus surgery was avoided.

Acknowledgments

The acknowledgments of the funding body, institutional head, co-workers, field assistants, local people etc. should be briefed and declaration of any conflict of interest related to the work.

Conflict of Interest

Not available

Financial Support

Not available

References

1. Huang YL, Chen CJ. Hirayama disease. *Neuroimaging Clinics*. 2011 Nov 1;21(4):939-50.
2. Al-Hashel JY, Abdelnabi EA, Ismail II. Monomelic amyotrophy (Hirayama disease): a rare case report & literature review. *Case Reports in Neurology*. 2020;12(3):291-8.
3. Raval M, Kumari R, Dung AA, Guglani B, Gupta N, Gupta R. MRI findings in Hirayama disease. *Indian Journal of Radiology and Imaging*. 2010 Oct;20(04):245-9.
4. Gowda BN, Kumar JM, Basim PK. Hirayama's disease—A rare case report with review of literature.

Journal of Orthopaedic Case Reports. 2013 Jul;3(3):11.

How to Cite This Article

Sachar S, AA Sivarajan, Vasanth CJ, Sachar S. A rare case of Hirayama disease. International Journal of Radiology and Diagnostic Imaging. 2022;5(4):101-103.

Creative Commons (CC) License

This is an open access journal, and articles are distributed under the terms of the Creative Commons Attribution-NonCommercial-ShareAlike 4.0 International (CC BY-NC-SA 4.0) License, which allows others to remix, tweak, and build upon the work non-commercially, as long as appropriate credit is given and the new creations are licensed under the identical terms.